eISBN: 978-1-60805-072-7

ISBN: 978-1-60805-378-0

# MOLECULAR ASPECTS OF HEPATOCELLULAR CARCINOMA

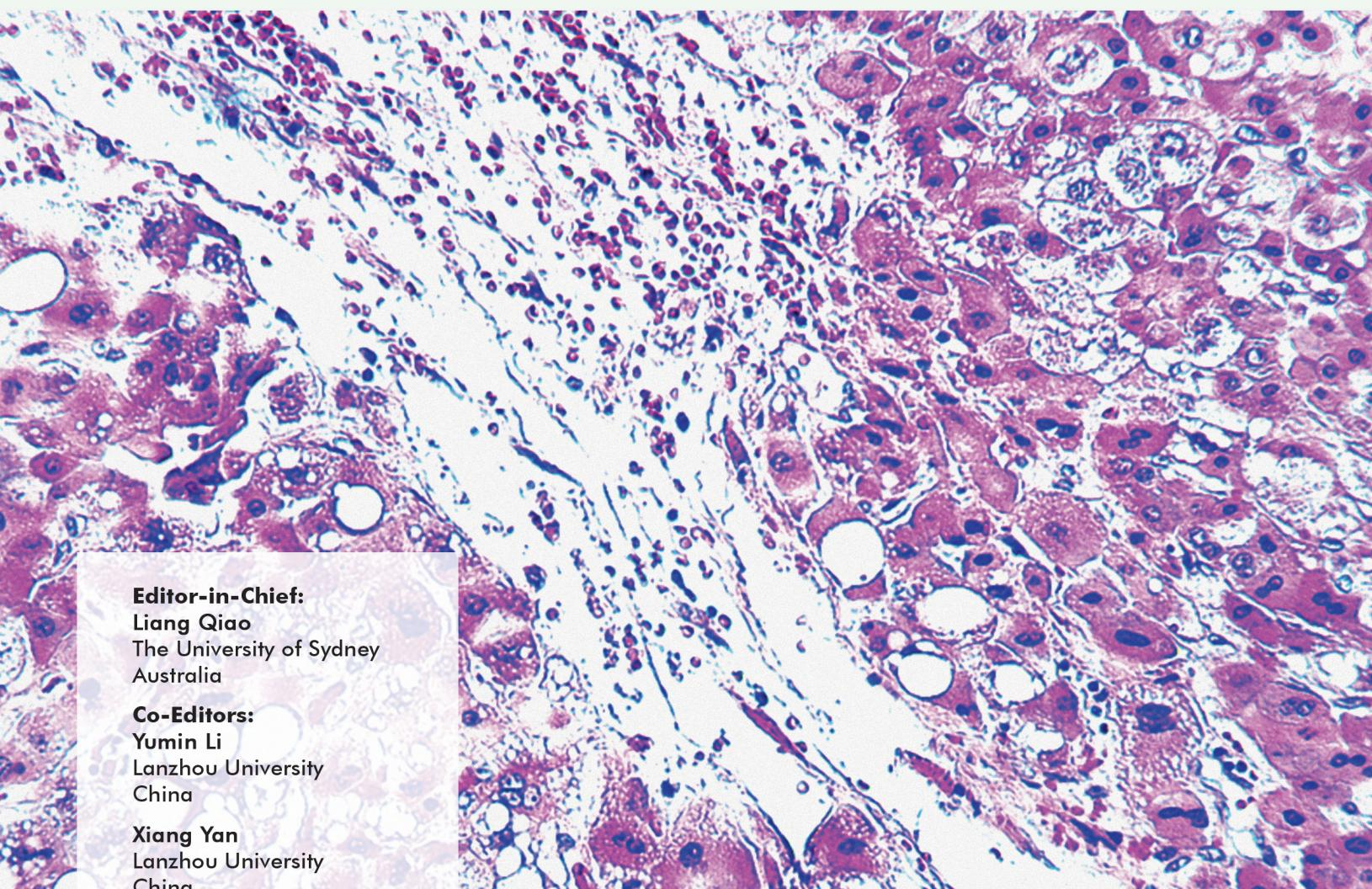

A detailed histological image showing a high-grade hepatocellular carcinoma. The image displays a dense arrangement of tumor cells with large, pleomorphic nuclei, prominent nucleoli, and extensive atypia. Some cells show clear cytoplasm, characteristic of cholangiocarcinoma. The background shows normal liver tissue with portal tracts and bile ducts.

**Editor-in-Chief:**  
**Liang Qiao**  
The University of Sydney  
Australia

**Co-Editors:**  
**Yumin Li**  
Lanzhou University  
China

**Xiang Yan**  
Lanzhou University  
China

**Jacob George**  
The University of Sydney  
Australia

Bentham   Books